PROVA PRATICA 2 – CASO CLINICO

Stenosi di arteria interventricolare prossimale

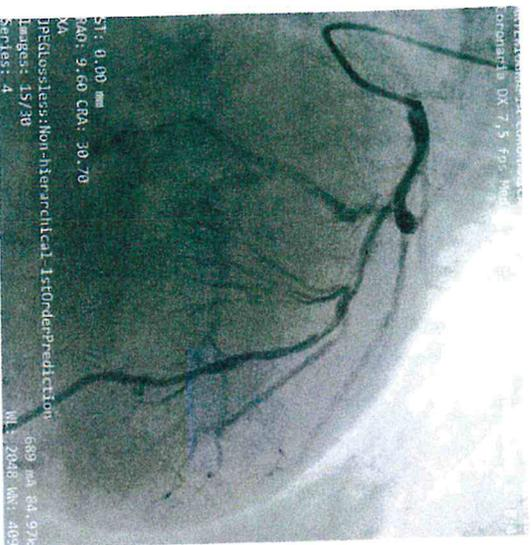

PROVA NON ESTERNA

17/12/25

PROVA PRATICA 3 – CASO CLINICO

Lesione di coronaria destra



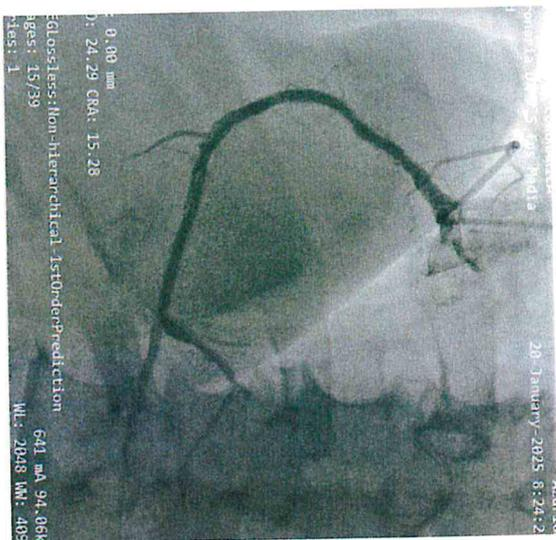

Lesione non ostacolo

17/12/2028 